Penile Schwannoma

Penile Schwannoma

Halit Talas¹, Özcan Kılıç², Tansu Güdelci²

¹Ankara University Faculty of Medicine, Department of Urology ²Etimesgut Military Hospital, Department of Urology

A 35-year-old patient with penile schwannoma located in the shaft of penis treated by surgical excision and diagnosed by S-100 immunperoxidase staining is reported in this article.

Key Words: Penile schwannoma, treatment, diagnosis

Bu makalede penis şaftına localize olmuş penil schwannoma lezyonu bulunan 35 yaşında bir vaka sunulmaktadır, tedavisinde cerrahi eksizyon yapılmış ve tanısı S-100 immünperoksidaz boyasıyla konmuştur.

Anahtar Kelimeler: Penil schwannoma, tedavi, tanı

Schwannoma is a neoplasm, originating from the Schwann cells of the neurons, which may occur in any region of the body, but is very rare in the penis (1). To our knowledge, penile schwannoma has been reported scarce in the literature. In this report, a case of a penile schwannoma is presented and characteristics are discussed.

Case Report

A 35-year-old white man presented for evaluation of an asymptomatic nodule on the dorsal aspect of the penile shaft (Figure 1). The patient was taken to the operating room after receiving intravenous antibiotics for profilaxy and underwent an operation including the excision of the nodule. It was well circumscribed and encapsulated. It had not infiltrated the deep layer of the penis.

During microscopic examination, he-

matoxylin-eosin staining revealed dense fasciculus formed by spindle shaped cells (Antoni A) mixed with edematous parts consisting of the sparse tumor cells (Antoni B). Pleomorphic appearance and mitosis are rarely seen and there were no hemorrhage and necrotic lesions. Special staining of the tumor using S-100 immunperoxidase was intensively positive and were negative for both actin and desmin (Figure 2). These findings are typical for the diagnosis of schwannoma. After 9 months follow-up period, no recurrence had been observed.

Discussion

Schwannomas are rare tumors and generally encountered in young and midlle-aged adults at the flexor surfaces of the extremities, neck, mediastinum are exceedingly rare in the penis (1,2). Schwannoma may be benign or malignant

Received: 16.02.2007 · Accepted: 03.05.2007

Corresponding author

Halit Talas Ankara Üniversitesi Tıp Fakültesi, Üroloji Anabilim Dalı, Ankara Phone :+90 (312) 508 28 17 Fax :+90 (312) 311 21 67 E-mail address :halittalas@yahoo.com



Figure 1. Macroscopic image of the patient's penile schwannoma

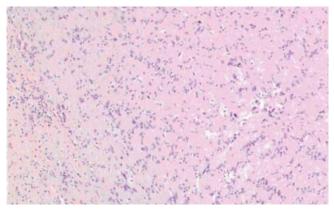

Figure 2. Antoni A (Verocay bodies) and Antoni B areas in the microscopic image of penile schwannoma (Hematoxylin Eosin reduced from x100)

tumors; malignancy is associated with von-Recklinghausen disease. Despite the abundant sensitive innervation of the penis and perineal skin, schwannomas of the penis are rarely reported in the literature (3-6).

The pathological hallmarks of schwannoma are the patterns of Antoni A and B areas. Because of

REFERENCES

- 1. Jiang R, Chen JH, Chen M *et al.* Male genital schwannoma, review of 5 cases. Asi J Androl 2003; 5: 251-4
- 2. Suzuki Y, Ishigooka M, Tomaru M et al. Schwannoma of the penis: report of a

S-100 protein, expressed in the supporting cells of the nervous system, in these tumors S-100 immunperoxidase stain should be used to establish the pathological diagnosis.

The treatment of this tumor is surgical removal. Because of schwannoma's being a benign disease, recurrence rarely occurs.

case and review of the literature. Int J Urol 1998; 30: 197-202

- Oberman HA, Sullenger G. Neurogenous tumors of the head and neck. Cancer 1967; 20: 1992-2001
- 4. Marsidi PJ, Winter CC. Schwannoma of

In spite of rare presentation of schwannomas which would be expected to occur on the dorsum of the penis, it is important to consider other differential diagnosis including lipoma, fibroma, atheroma, leimyosarcoma and Peyronie's disease.

the penis. Urol 1980; 16: 303-4

- Mayersak JS, Vivciano CJ, Barbiarz JW. Schwannoma of the penis. J Urol 1995; 153: 1931-2
- 6. Sato D, Kase T, Tajima M *et al.* Penile schwannoma. Int J of Urol 2001; 8: 87-89