# Idiopathic scrotal calcinosis: A rare scrotal skin disorder

İdiopatik skrotal kalsinozis: Ender görülen skrotal deri hastalığı

# Bekir Suha Parlaktaş<sup>1</sup>, Nihat Uluocak, Reşit Doğan Köseoğlu<sup>2</sup>, Fikret Erdemir, Engin Sezer<sup>3</sup>

- Gaziosmanpasa University, Medical School,
- Department of Urology, Tokat
- <sup>2</sup> Gaziosmanpasa University, Medical School,
- Department of Pathology, Tokat
- <sup>3</sup> Gaziosmanpasa University, Medical School, Department of Dermatology, Tokat

Idiopathic scrotal calcinosis (ISC) is a rare benign disorder of scrotal skin which presents with multiple, asymptomatic nodules on the scrotum. In this text, we report a 44-year old man, who admitted to urology department outpatient clinic with a history of multiple, painless, firm swellings on his scrotum for about twenty year. After excision of the nodules under local anesthesia histopathologic examination was performed. Typical histologic features of idiopathic scrotal calcinosis were observed. Since few cases have been reported in the literature, herein we present a case of idiopathic scrotal calcinosis and a short review of the literature.

Key words: Scrotum, calcinosis

İdiopatik skrotal kalsinozis (İSK) skrotum derisinde birden çok sayıda asemptomatik nodül olusumuyla karakterize nadir görülen benign bir hastalıktır. Skrotum derisinde yaklasık yirmi yıldır çok sayıda, ağrısız, sert nodülleri olan bir hastanın lezyonları lokal anestezi ile eksize edildi ve histopatolojik olarak İSK tanısı konuldu. Bu çalışmada nadir görülen bir hastalık olan İSK literatür eşliğinde sunulmuştur.

Anahtar sözcükler: Skrotum, kalsinozis

diopathic scrotal calcinosis (ISC) is a rare benign disease of scrotal skin, which presents with multiple, asymptomatic nodules on the scrotum appearing in childhood or early adulthood (1). The main controversy is about the etiology of the entity, whether it is idiopathic or occurs due to a proceeding systemic or metabolic disorder (1). Because of its rarity and controversial nature of its development, we present a case of ISC in this report.

#### **Case report**

A 44-year-old man was referred to the outpatient clinic of urology with a twenty year history of painless subcutaneous nodules on the scrotum. Physical examination revealed about twenty-three painless, well-circumscribed subcutaneous nodules in varying diameters on the scrotum (Fig.1). There was no history of systemic, metabolic, endocrinologic, neoplastic or autoimmune diseases, scrotal trauma or inflammatory disorder of scrotum. Routine laboratory examinations, including serum calcium, phosphorus and parathyroid hormone showed no abnormality. The nodules were extirpated surgically under local anaesthesia and the patient's postoperative course was uneventful. The cut surfaces of the nodules were in a yellowish-whitish, chalky appearance macroscopically. Histopathologic examination under light microscopy revealed amorphous calcified areas located in the dermis. Extensive fibrotic areas and foreign body reactions were also present within the lesions. No epithelial lining was noted (Fig. 2).

Phone

E-mail

Fax

Corresponding Author

Kat:2, No:4, 60100 Tokat, Turkey :0 542 23217 09

Bekir Suha Parlaktas Meylana Sitesi 2 Blok

Received: Feb 06, 2004 • Accepted: Oct 11, 2004

:+90 356 213 31 79

: bsuha@mynet.com

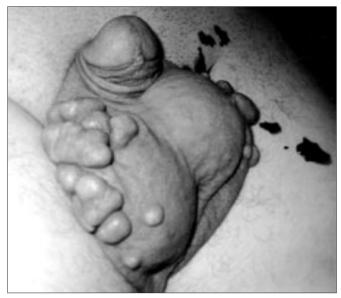

Fig. 1. Scrotal nodules on both sides of the scrotum

## Discussion

The disease was first described by Hutchinson in 1888 and was named as "Idiopathic scrotal calsinosis" by Shapiro et al. (2). Surgical excision of the lesions is the treatment of choice (1-3). The etiology has been disputed (1-3). No evidence of endocrinologic, metabolic, systemic disorder or any biochemical alteration had been shown to be the reason for ISC (1). There is still a controversy on the pathogenic mechanisms of ISC, whether it is idiopathic or develops upon a preexisting epidermal cyst (2-4). Absence of the epithelial lining within the lesions supports the theory of idiopathic etiology (1-3). Wright et al. presented nine patients with a conclusion that; the condition is truly idiopathic (2). In contrast, Saad et al. reported three patients with ISC and they concluded that, this disorder is not idiopathic and epidermal conclusion cysts play a major role in the pathogenesis of the disease (5).

Recent papers proposed the theory of dystrophic calcification of the epidermal cysts as a cause of ISC due to the appearance of squamous epithelial cells around these calcified areas (6,7). Swineheart et al. described this epidermal cyst theory in detail (8). According to them, calcification of epithelial cysts occurs after an inflammatory reaction, which triggers a degenerative process and eventually leads to loss of epithelial lining of these cysts. Many other authors supported their concept with relevant findings (6-8). The etiology of the dystrophic calcification is also a subject of controversy (6,7). According to the findings of Veress and Feinstein, minor trauma may play a role in the initiation process of this pathology, whereas in other studies dystrophic calcification of Dartos muscle was shown to be

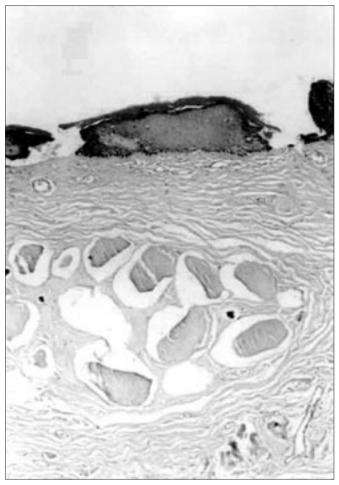

Fig. 2. Amorphous calcified deposits in large fibrotic areas (HE,  $\times 40$ )

the basis of ISC (9,10). In a recent report of Pabuccuoglu et al. it is speculated that, Dartoic muscle degeneration and necrosis seem to be the most important factor in the pathogenesis of this disorder, and dystrophic calcification deposits eventually form in the disease due to this initiating process of muscular degeneration (11). To solve the dilemma about the etiology and terminology of scrotal skin calcifications, Dini et al. put forward an opinion that, the term idiopathic should be used for the cases without an undefined etiology rather than the whole cases (12).

In light microscopic examination of all the specimens we could not observe any epidermoid or pilar cysts and there was no epithelial lining around the lesions. According to these light microscopic findings, the etiology of the disease in our patient could not be ruled out definitely and the case was considered to be idiopathic. We thought that if we have made histological study of the lesions in the early stages of formation, associated with immunohistochemical investigations, we could have found the specific features of these dystrophic calcifications.

## References

- Michl UHG, Gross AJ, Loy V, et al. Idiopathic calcinosis of the scrotum – a specific entity of the scrotal skin. Scand J Urol Nephrol 1994;28:213-217.
- 2. Wright S, Navsaria H, Leigh IM. Idiopathic scrotal calcinosis is idiopathic. J Am Acad Dermatol 1991;24:727-230.
- Song DH, Lee KH, Kang WH. Idiopathic calcinosis of the scrotum: Histopathologic observations of fifty-one nodules. J Am Acad Dermatol 1988;19:1095-1101.
- 4. Ozgenel GY, Kahveci R, Gulaydan F, et al. Idiopathic scrotal calcinosis. Annals Plas Surg 2002;48:453-454.
- Saad AG, Zaatari GS. Scrotal calcinosis: is it idiopathic. Urology; 57:365.
- 6. Akosa AB, Gilliland EA, Ali Mh, et al. Idiopathic scrotal calcinosis: a possible aetiology reaffirmed. Br J Plas Surg 1989;42:324-327.

- 7. Ito A, Sakamoto F, Ito M. Dystrophic scrotal calcinosis originating from benign eccrine epithelial cysts. Br J Dermatol 2001;144:146-150.
- Swineheart JM, Golitz LE. Scrotal calcinosis. Arch Dermatol 1982; 118:985-988.
- 9. Veress B, Malik M, Idiopathic scrotal calcinosis. East Afr Med J 1975;152:705-710.
- Feinstein A, Kahana M, Levy A. Idiopathic scrotal calcinosis and vitiligo of the scrotum. J Am Acad Dermatol 1984;11:519-520.
- 11. Pabuccuoglu U, Canda MS, Guray M, et al. The possible role of dartoic muscle degeneration in the pathogenesis of idiopathic scrotal calcinosis. Br J Dermatol 2003;827-829.
- 12. Dini M, Colafranceschi M. Should scrotal calcinosis still be termed idiopathic?. Am J Dermatopathol 1998;20:399-402.